

Clinical Image

Gum hypertrophy in a patient treated with cyclosporine

Running title: gum hypertrophy and cyclosporine

Ioannis Alexiou

Department of Rheumatology and Clinical Immunology, University General Hospital of Larissa, 40110 Larissa, Greece
Corresponding Author's e-mail: ioalexiou@med.uth.gr

Keywords- Adverse reactions; autoimmunity; autoimmune rheumatic diseases; cyclosporine; gum hypertrophy; treatment



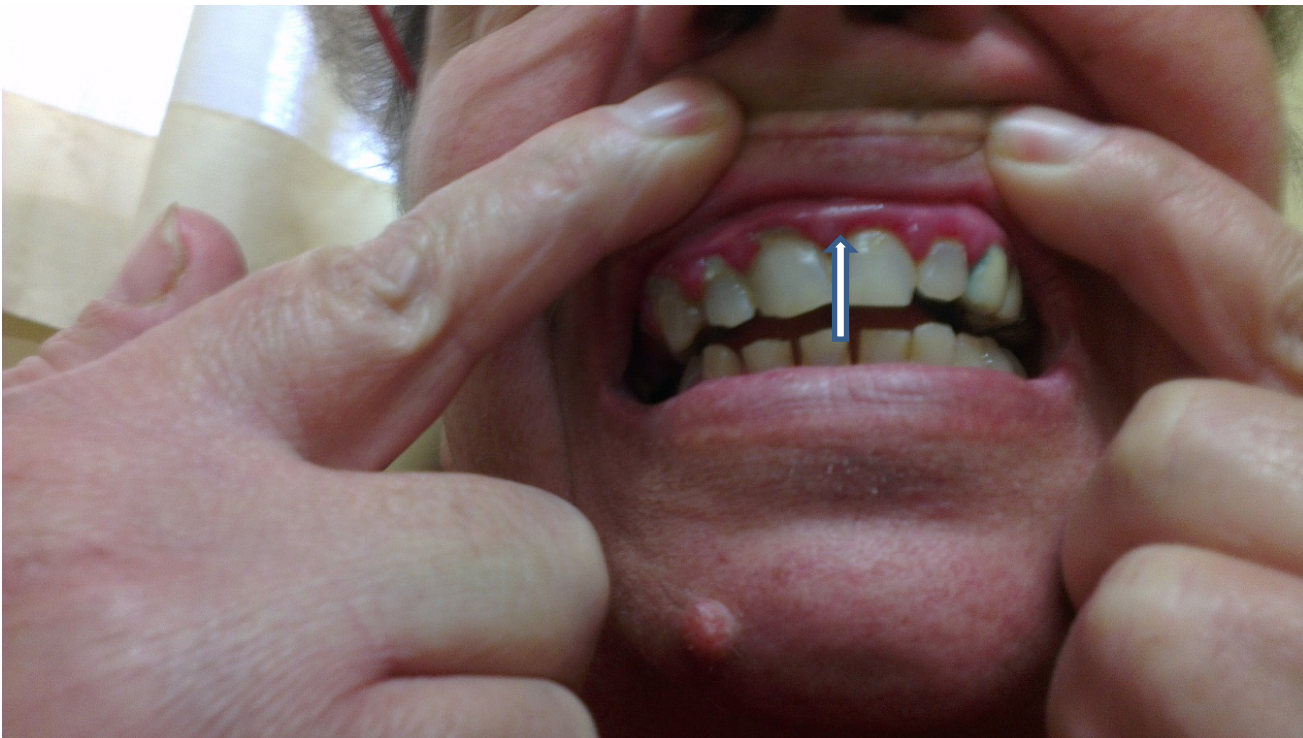

Fig. 1 Gum hypertrophy. A rare but well-known side effect of cyclosporine

AUTHORS CONTRIBUTION

The author prepared the manuscript and the artwork. The author approves the final version of the manuscript.

CONFLICT OF INTEREST

The Author declares no conflict of interest