

## Clinical Image

# *Post infectious vasculitis*

Running title: infection and vasculopathy

**Ioannis Alexiou**

Department of Rheumatology and Clinical immunology, General University Hospital of Larissa, 40110 Larissa Greece  
Corresponding Author's e-mail: ioalexiou@med.uth.gr

Received 28 February March 2022; accepted 23 March 2022

**Keywords-** Adverse reactions; autoimmunity; autoimmune rheumatic diseases; cyclosporine; gum hypertrophy; treatment



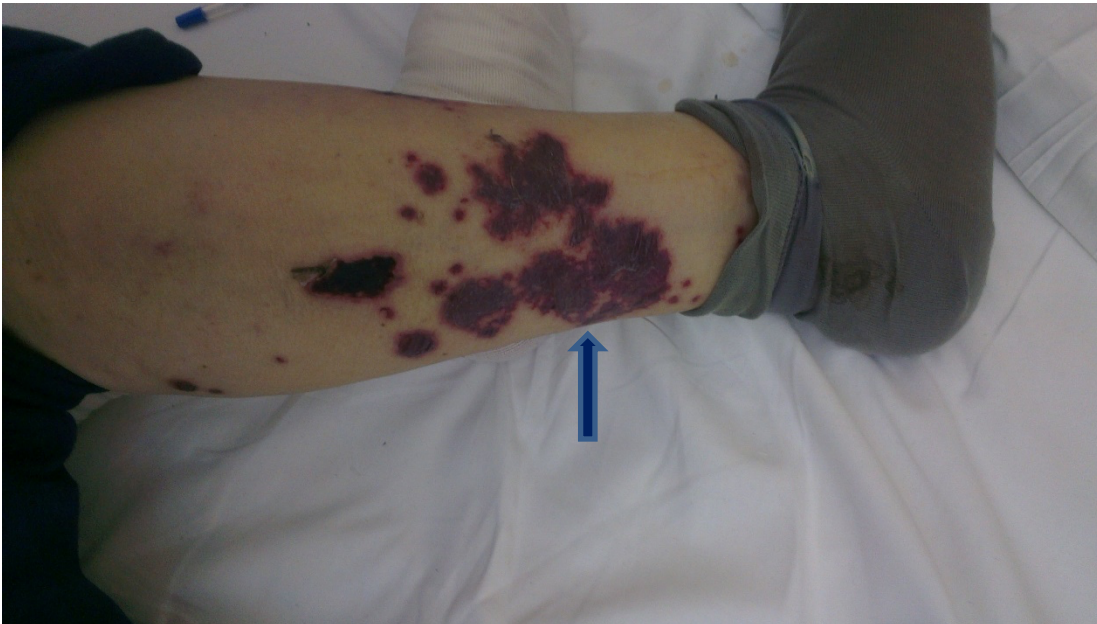

**Fig. 1** Post infectious vasculitis. Hemorrhagic cutaneous damage fully recovered after antibiotic treatment.